## Author's Accepted Manuscript

Sensitivity of Visual Evoked potentials and Spectral Domain Optical Coherence Tomography in Early Relapsing Remitting Multiple Sclerosis

Raed Behbehani, Samar Ahmed, Jasem Al-Hashel, Rossen T Rousseff, Raed Alroughani



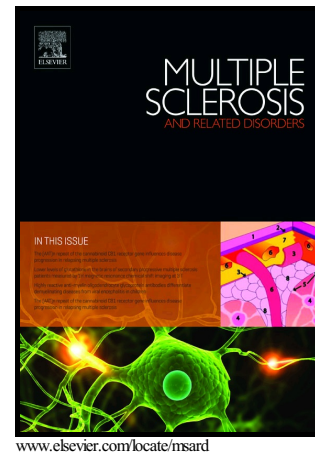

PII: S2211-0348(16)30227-9  
DOI: <http://dx.doi.org/10.1016/j.msard.2016.12.005>  
Reference: MSARD503

To appear in: *Multiple Sclerosis and Related Disorders*

Received date: 27 April 2016  
Revised date: 26 November 2016  
Accepted date: 10 December 2016

Cite this article as: Raed Behbehani, Samar Ahmed, Jasem Al-Hashel, Rossen T Rousseff and Raed Alroughani, Sensitivity of Visual Evoked potentials and Spectral Domain Optical Coherence Tomography in Early Relapsing Remitting Multiple Sclerosis, *Multiple Sclerosis and Related Disorders* <http://dx.doi.org/10.1016/j.msard.2016.12.005>

This is a PDF file of an unedited manuscript that has been accepted for publication. As a service to our customers we are providing this early version of the manuscript. The manuscript will undergo copyediting, typesetting, and review of the resulting galley proof before it is published in its final citable form. Please note that during the production process errors may be discovered which could affect the content, and all legal disclaimers that apply to the journal pertain.

# Sensitivity of Visual Evoked potentials and Spectral Domain Optical Coherence Tomography in Early Relapsing Remitting Multiple Sclerosis

Raed Behbehani<sup>1,2</sup>, Samar Ahmed<sup>3,4</sup>, Jasem Al-Hashel<sup>3,5</sup>, Rossen T Rousseff<sup>3</sup>, Raed Al-roughani<sup>1,6</sup>

<sup>1</sup>Ophthalmology Clinic, Dasman Institute, Dasman, Kuwait.

<sup>2</sup>Al-Bahar Ophthalmology Center, Ibn Sina Hospital, Kuwait

<sup>3</sup>Department of Neurology, Ibn Sina Hospital, Kuwait

<sup>4</sup>Department of Neurology and Psychiatry, Minia University, Egypt

<sup>5</sup>Department of Medicine, Faculty of Medicine, Kuwait University, Kuwait

<sup>6</sup>Division of Neurology, Amiri Hospital, Sharq, Kuwait

\* Corresponding Author: Raed Behbehani, MD, **FRCSC**, P.O Box 1180, Dasman 15462, Kuwait.

Tel.: 965 2224 2999; Fax: 965 2249 2406. Email: [raed.behbehani@dasmaninstitute.org](mailto:raed.behbehani@dasmaninstitute.org)

**keywords** : Optical Coherence tomography, Retinal Nerve Fiber Layer, Ganglion cell/inner plexiform layer, Multiple Sclerosis, Axonal loss, Visual Evoked Potentials

متن کامل مقاله

دریافت فوری ←

**ISI**Articles

مرجع مقالات تخصصی ایران

- ✓ امکان دانلود نسخه تمام متن مقالات انگلیسی
- ✓ امکان دانلود نسخه ترجمه شده مقالات
- ✓ پذیرش سفارش ترجمه تخصصی
- ✓ امکان جستجو در آرشیو جامعی از صدها موضوع و هزاران مقاله
- ✓ امکان دانلود رایگان ۲ صفحه اول هر مقاله
- ✓ امکان پرداخت اینترنتی با کلیه کارت های عضو شتاب
- ✓ دانلود فوری مقاله پس از پرداخت آنلاین
- ✓ پشتیبانی کامل خرید با بهره مندی از سیستم هوشمند رهگیری سفارشات