

Accepted Manuscript

Title: Hallux Valgus Interphalangeus: Reliability of Radiological Assessment

Authors: Ihab Hujazi, Rafik Yassa, Hannah Sevenoaks, Mahdi Khalfaoui, Jim Barrie



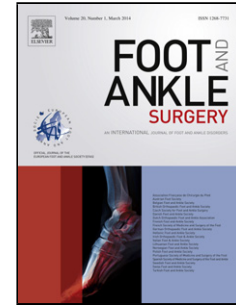

PII: S1268-7731(18)30103-6
DOI: <https://doi.org/10.1016/j.fas.2018.03.005>
Reference: FAS 1172

To appear in: *Foot and Ankle Surgery*

Received date: 17-9-2017
Revised date: 5-3-2018
Accepted date: 19-3-2018

Please cite this article as: Hujazi Ihab, Yassa Rafik, Sevenoaks Hannah, Khalfaoui Mahdi, Barrie Jim. Hallux Valgus Interphalangeus: Reliability of Radiological Assessment. *Foot and Ankle Surgery* <https://doi.org/10.1016/j.fas.2018.03.005>

This is a PDF file of an unedited manuscript that has been accepted for publication. As a service to our customers we are providing this early version of the manuscript. The manuscript will undergo copyediting, typesetting, and review of the resulting proof before it is published in its final form. Please note that during the production process errors may be discovered which could affect the content, and all legal disclaimers that apply to the journal pertain.

Title:

Hallux Valgus Interphalangeus: Reliability of Radiological Assessment.

Authors names and affiliations:

Ihab Hujazi¹, Rafik Yassa¹, Hannah Sevenoaks¹, Mahdi Khalfaoui¹, Jim Barrie²

1-North West Deanery, United Kingdom.

2-Trauma and Orthopaedics Department, Royal Blackburn and Burnley Hospitals,
East Lancashire Hospitals Trust, United Kingdom.

Corresponding author

Mr Ihab Hujazi

Address: 25 Wrenswood Drive, Worsley, Manchester, United Kingdom

Post code: M28 7GS

Tel: + 44 7765026493

Email: hujazi@yahoo.com

Highlights for project: Hallux Valgus Interphalangeus: Reliability of Radiological Assessment.

- Reliable radiographic measurement of hallux valgus interphalangeus deformity has a role in guiding surgical management.
- Three observers assessed hallux valgus interphalangeus using three radiological measurements and intra-class correlation coefficients were calculated to assess agreement.
- Reliability is good to excellent among the radiological techniques used to assess hallux valgus interphalangeus.

متن کامل مقاله

دریافت فوری ←

ISIArticles

مرجع مقالات تخصصی ایران

- ✓ امکان دانلود نسخه تمام متن مقالات انگلیسی
- ✓ امکان دانلود نسخه ترجمه شده مقالات
- ✓ پذیرش سفارش ترجمه تخصصی
- ✓ امکان جستجو در آرشیو جامعی از صدها موضوع و هزاران مقاله
- ✓ امکان دانلود رایگان ۲ صفحه اول هر مقاله
- ✓ امکان پرداخت اینترنتی با کلیه کارت های عضو شتاب
- ✓ دانلود فوری مقاله پس از پرداخت آنلاین
- ✓ پشتیبانی کامل خرید با بهره مندی از سیستم هوشمند رهگیری سفارشات